





Lichen Planopilaris

Pearls

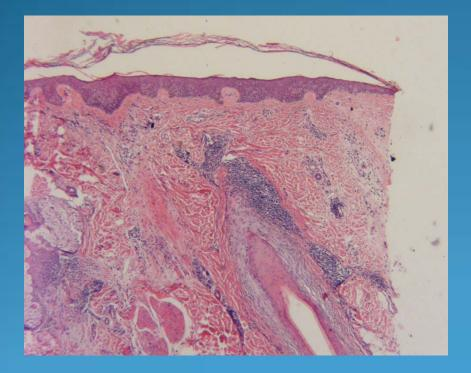

Lymphocytic inflammation upper 1/3 hair follicle
Usually no interfollicular involvement unless there is classic LP between follicles